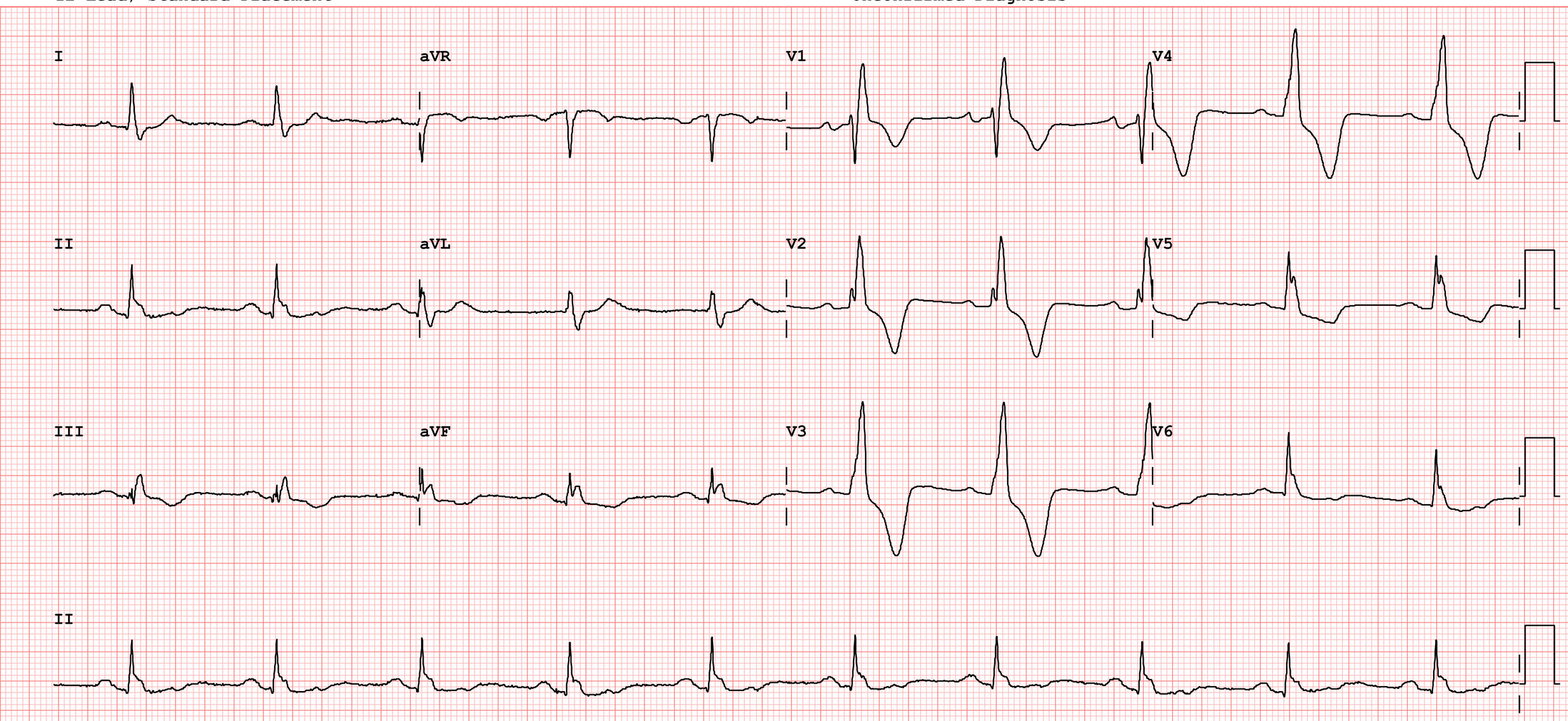
BUDDE MAMATHA 30/09/2020 11:13:08

30 Years Female SRINIVASA HEART CENTRE,HNK,WGL.

Rate	61	. SINUS RHYTHM	normal P axis, V-rate 50- 99
RR	984	. BORDERLINE PROLONGED PR INTERVAL	PR >202, V-rate 50- 90
PR	206	. PROBABLE LEFT ATRIAL ENLARGEMENT	P >50mS, <-0.10mV V1
QRSD	143	. RIGHT BUNDLE BRANCH BLOCK	QRSd>120, terminal axis(90,270)
QT	444	. BORDERLINE ST DEPRESSION, LATERAL LEADS	ST <-0.07mV, I aVL V5 V6
QTcB	448		
QTcF	446		
--AXIS--			
P	65		
QRS	45		
T	-29		

- ABNORMAL ECG -

12 Lead; Standard Placement Unconfirmed Diagnosis



Device: Speed: 25 mm/sec Limb: 10 mm/mV Chest: 10.0 mm/mV F 60~ 0.15-150 Hz 100B CL P?